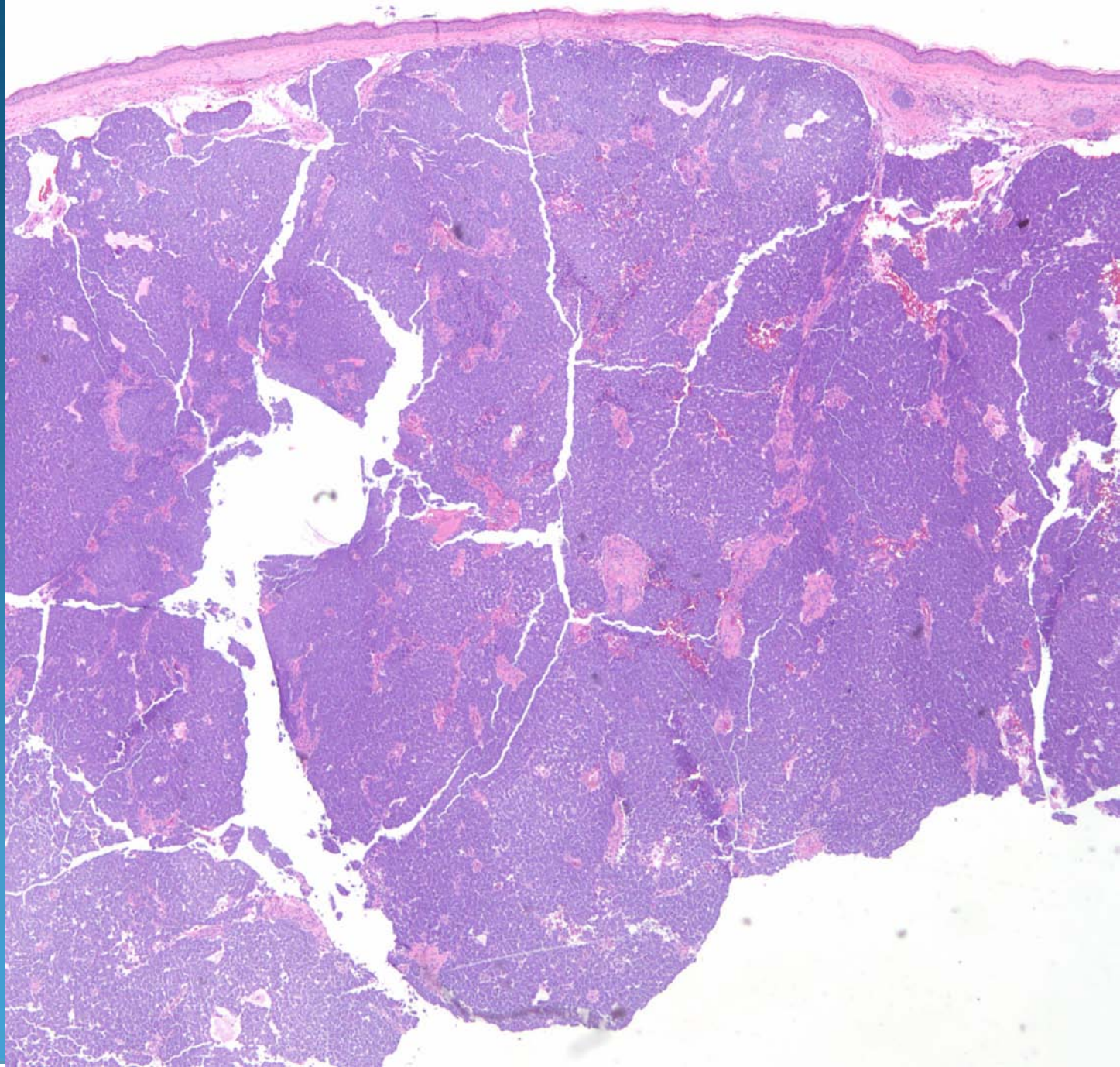
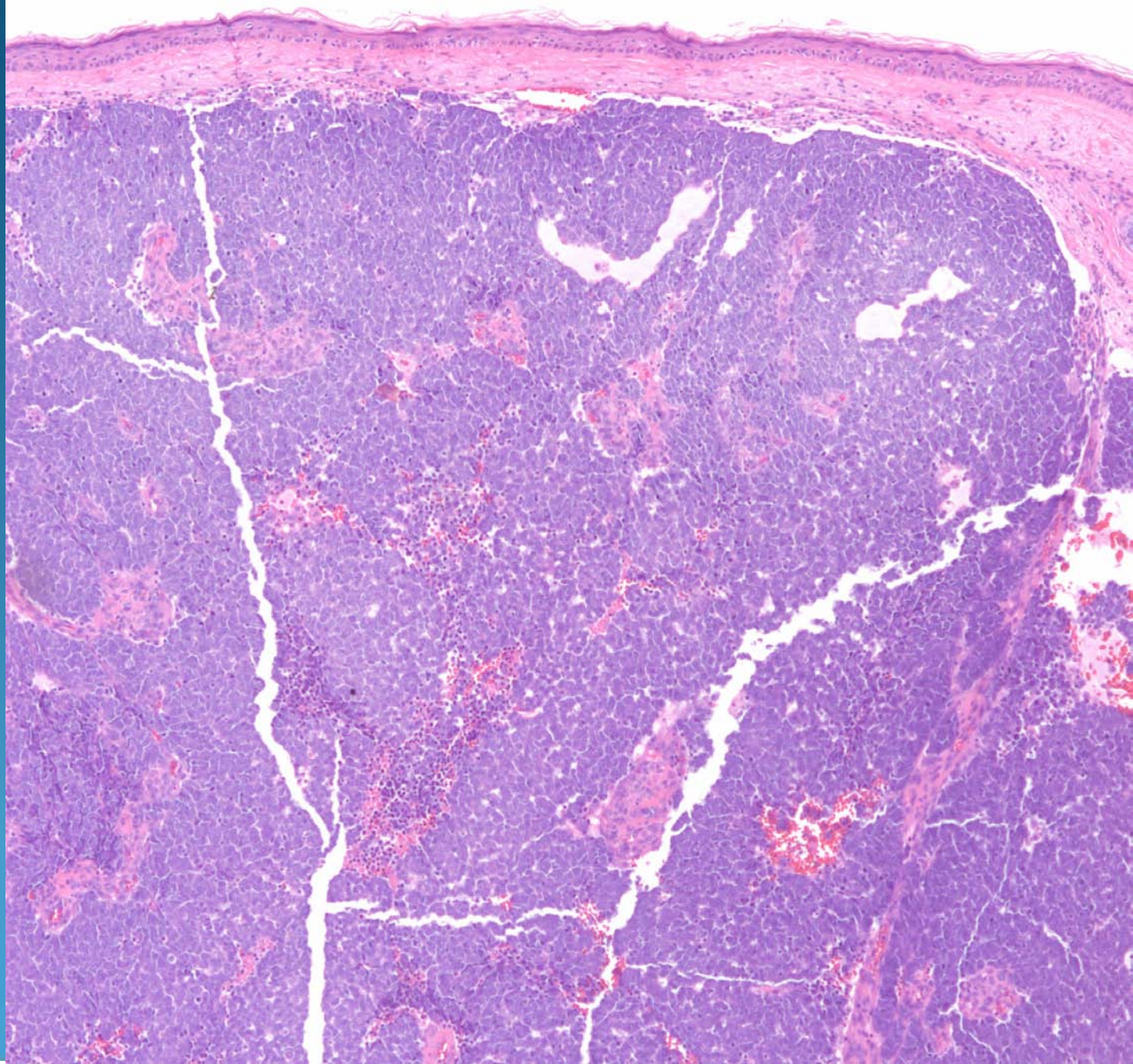
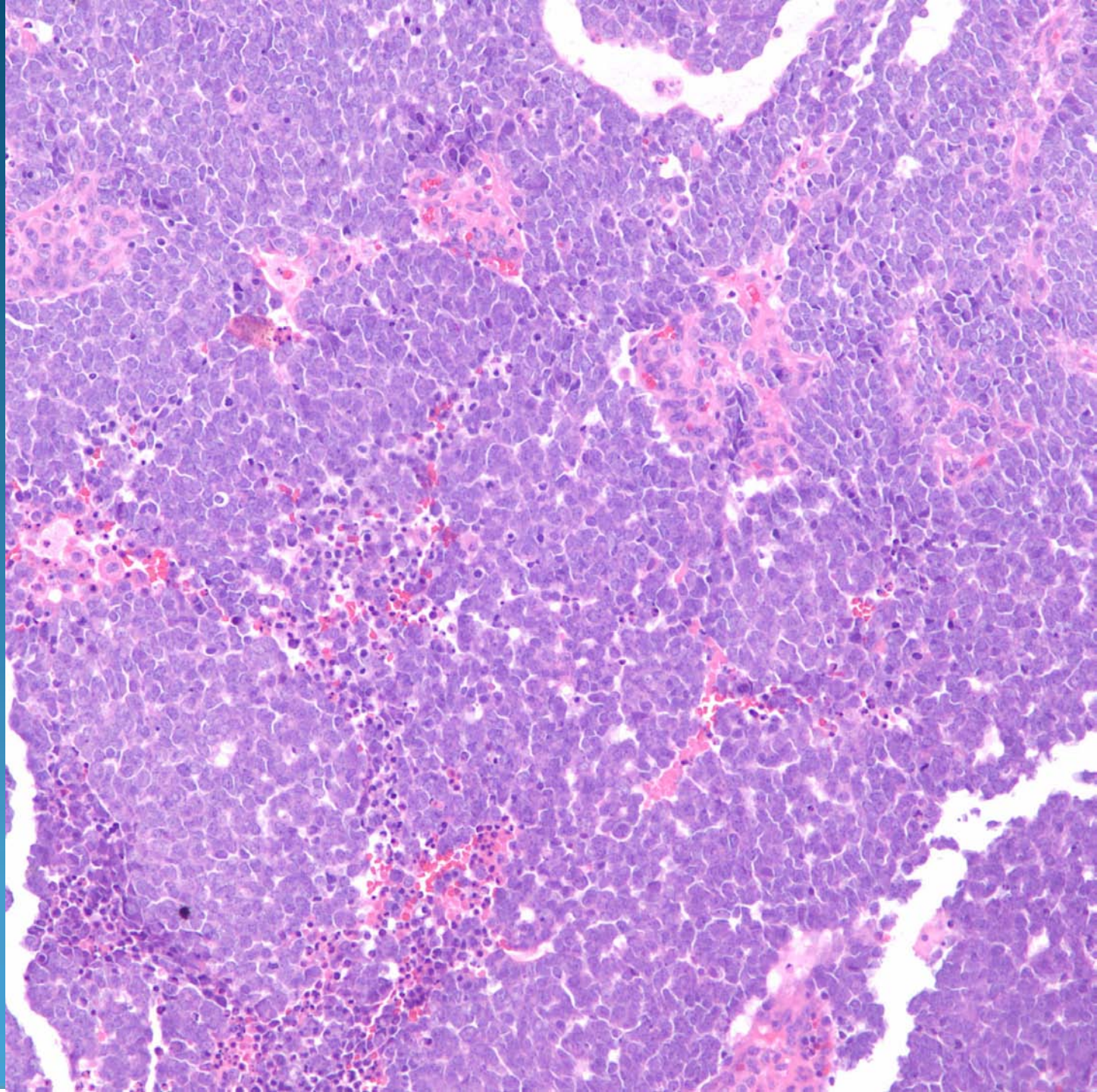
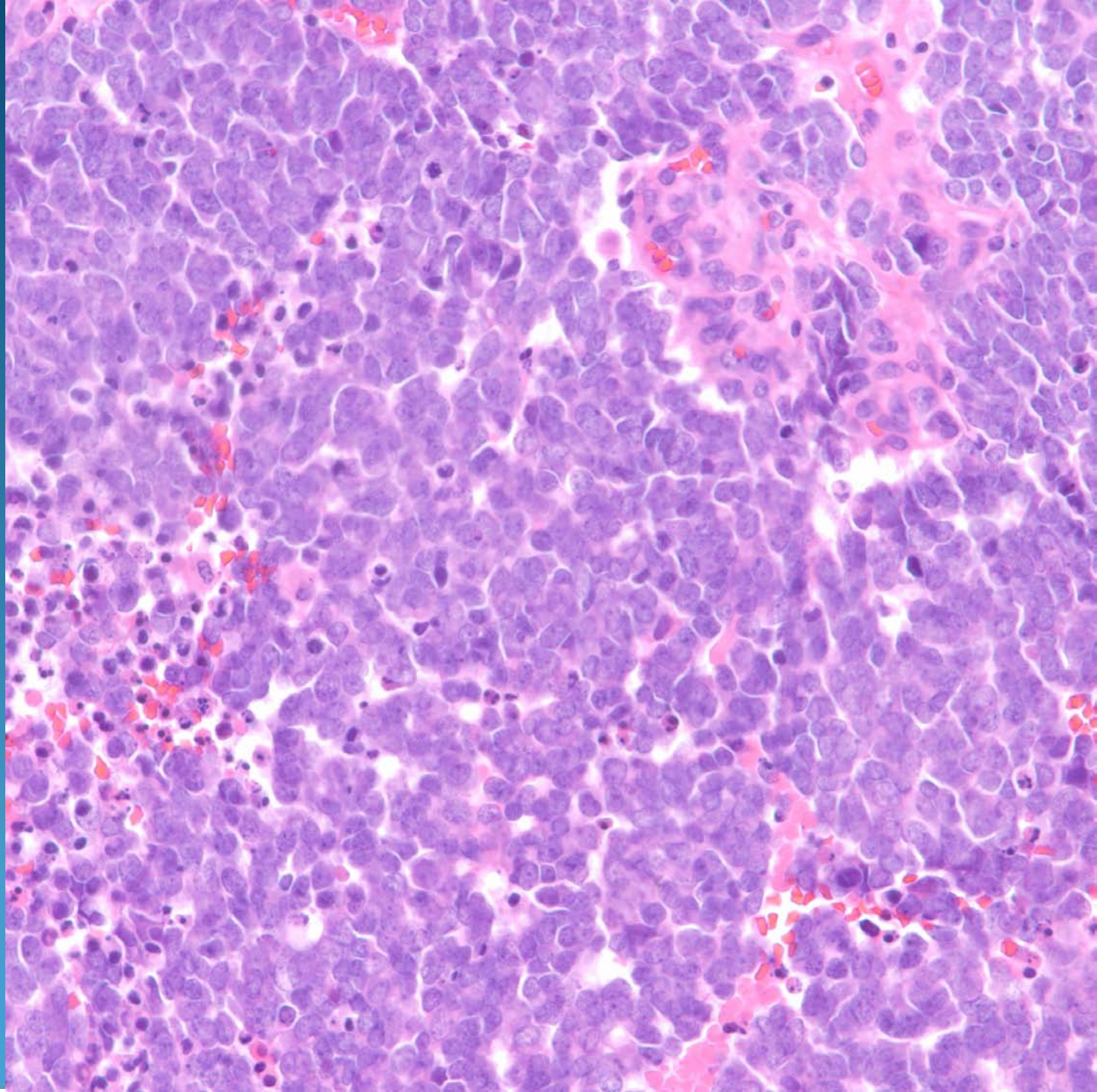
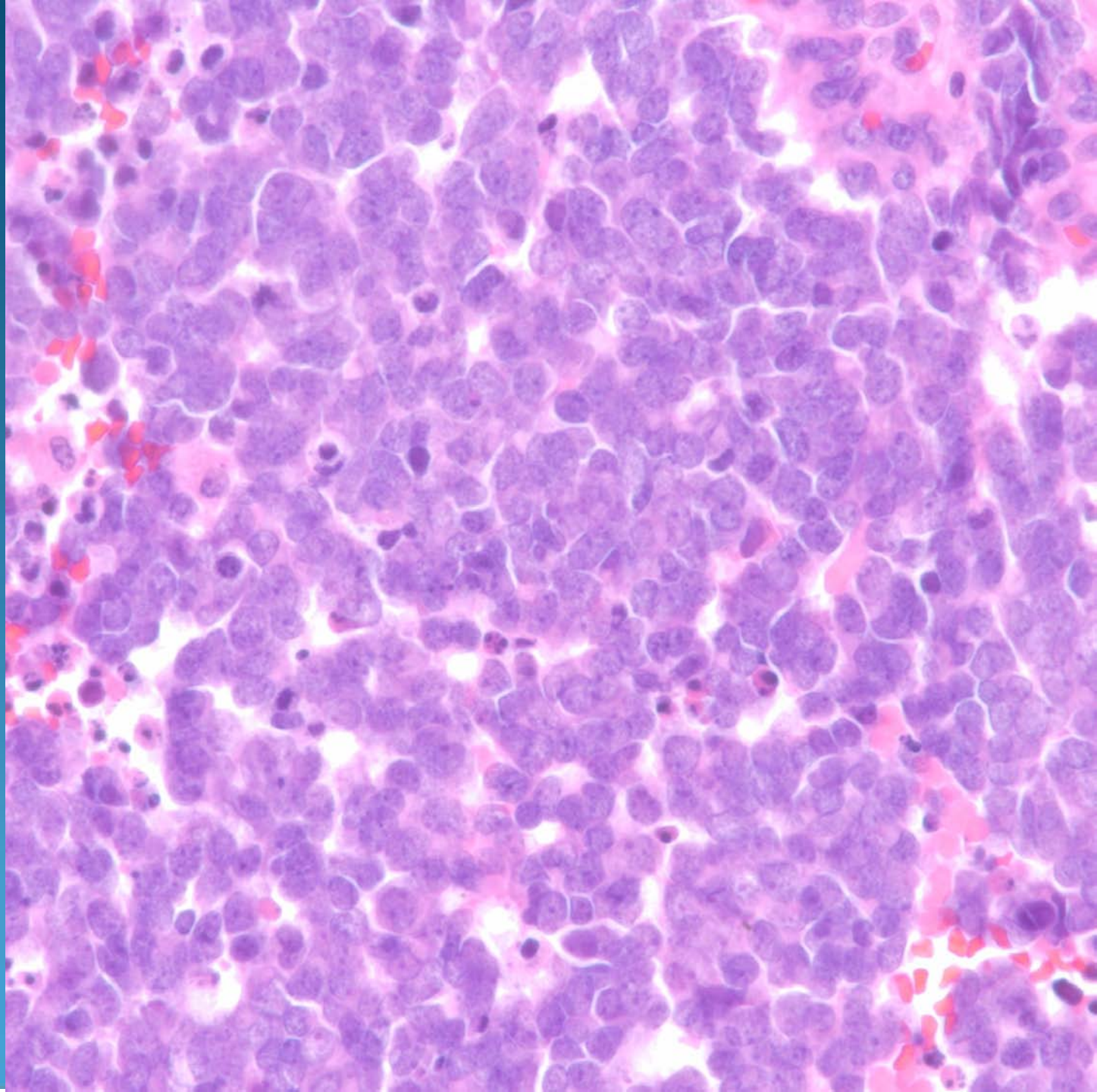




Cytokeratin 20

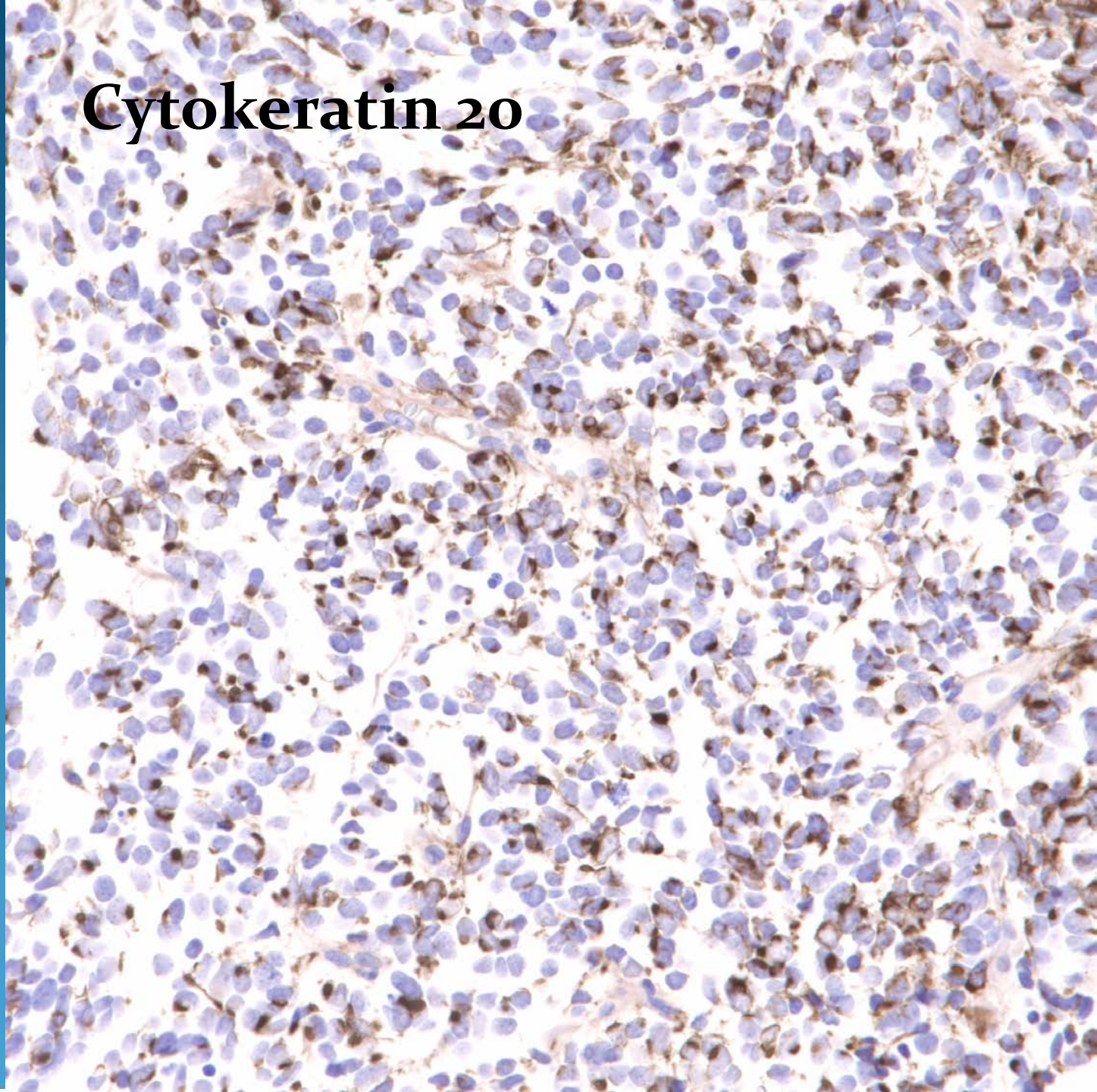

Synaptophysin



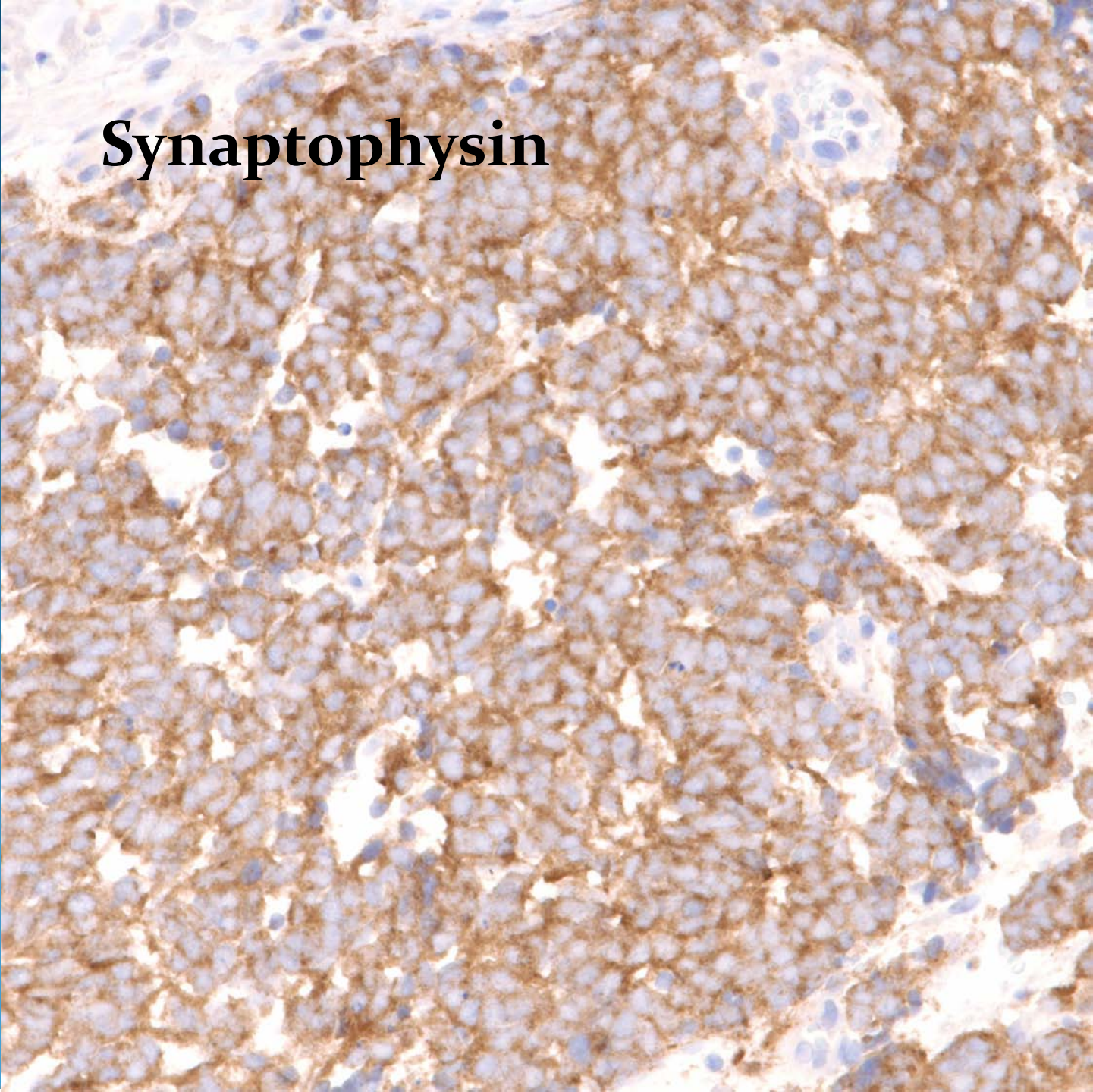

Merkel Cell Carcinoma

Pearls



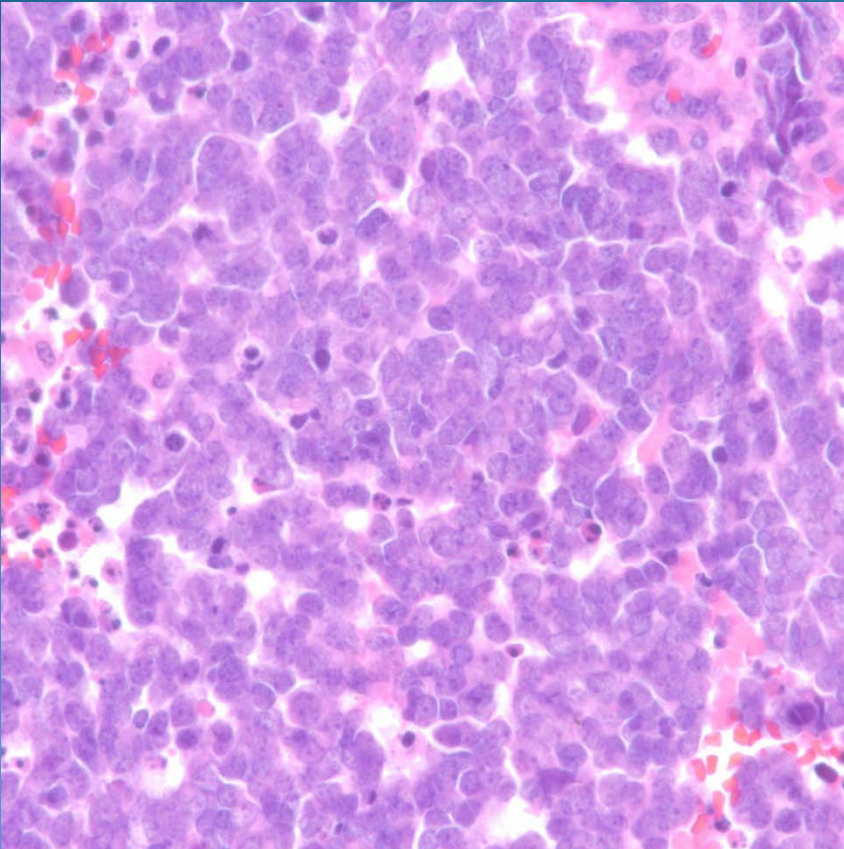

- Dense blue cellular tumor in the dermis
- Mitotically active
- Nuclear molding
- Stippled “salt and pepper” chromatin